Hospital : Centre Pédiatrique de Lyon

Challenge: Resection of a large femoral tumor while preserving the femoral head, followed by an allograft reconstruction

## Femoral tumor resection + allograft reconstruction

Beside planning the bone tumor resection and designing the associated resection guide,

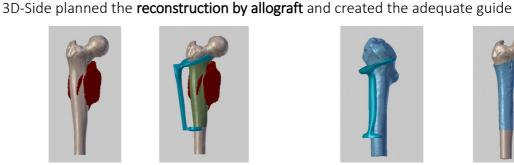

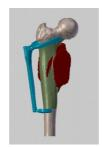





Bone tumor resection (green)

Reconstruction by allograft (blue)

By means of high-tech 3D-Printing the anatomical models of the patient and the allograft and the resection guides were produced



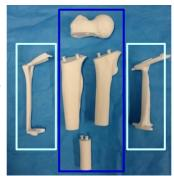

Allograft cutting guide

Anatomical models

The anatomical models supported the surgeon during surgery. The surgical guides allowed to resect the bone tumor accurately and to extract a perfectly fitting allograft.

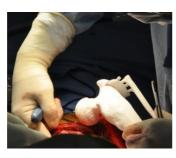

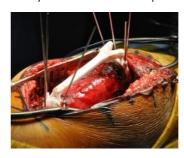

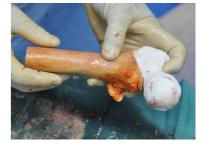

0 D U

C

0